NICE (NBI International Colorectal Endoscopic) Classification Baseret på Olympus Narrow Band Imaging

	Type 1	Type 2	Type 3
<i>Sample image</i>			
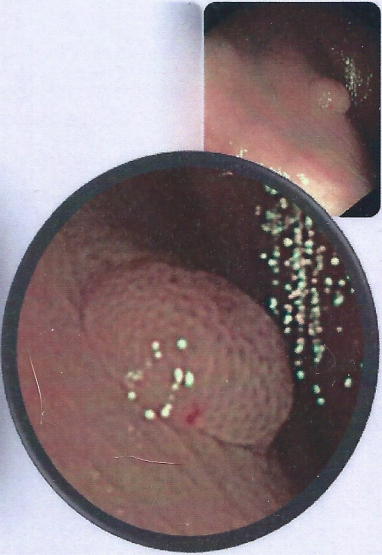

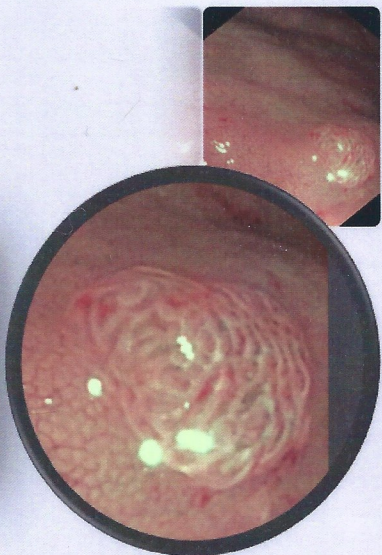

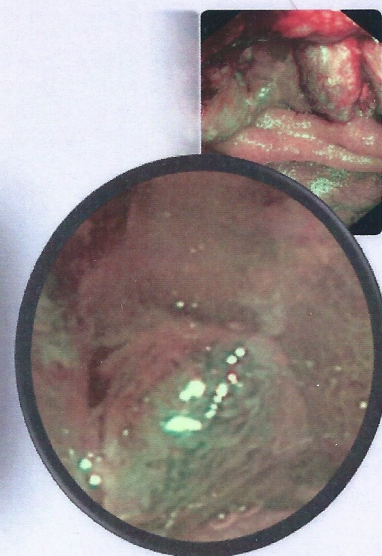

Color	Same or lighter than background	Browner relative to background (verify color arises from vessels)	Brown to dark brown relative to background; sometimes patchy whiter areas
Vessels	None, or isolated lacy vessels may be present coursing across the lesion	Brown vessels surrounding white structures	Has area(s) of disrupted or missing vessels
Surface Pattern	Dark or white spots of uniform size, or homogeneous absence of pattern	Oval, tubular or branched white structures surrounded by brown vessels	Amorphous or absent surface pattern
<i>Most likely pathology</i>	<i>Hyperplastic</i>	<i>Adenoma</i>	<i>Deep submucosal invasive cancer</i>