The Paris Classification Morfologi (beskrivelse af neoplasi fund)

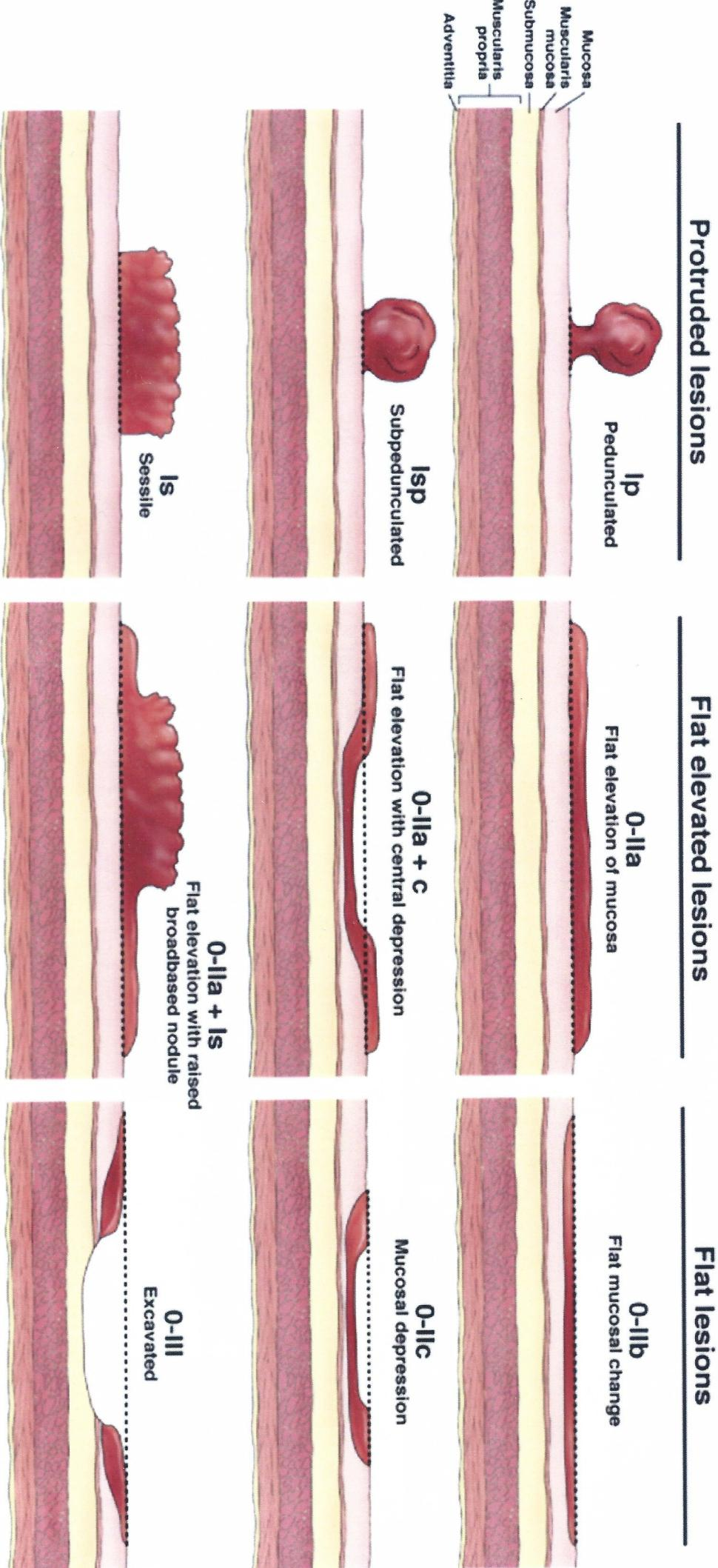

The Paris Classification Morfologi (beskrivelse af neoplasi fund)

1p



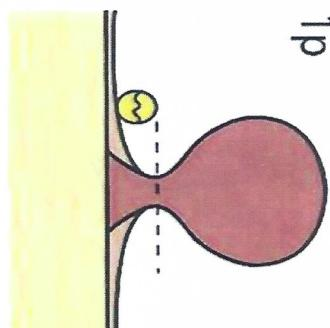

1s



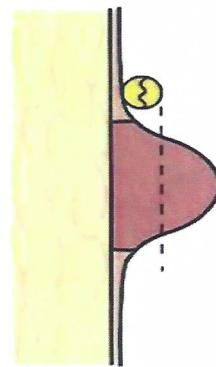

2a



2b

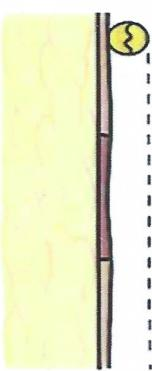

Type 1 er polypper

Type 2 er flade eller "depressed"
læsioner

Type 2a and 2b er flade

2c



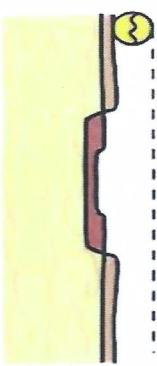

Type 2c inkl. varianter er "depressed"

2a + 2c



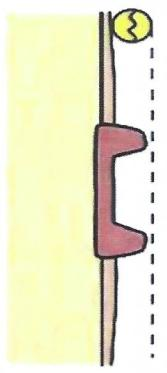

2c + 2a

